S. N O.	OPD NO.	Name Age/sex	Diagnosis	Radiographic findings	Treatment plan
1.	19303	Vishwamohan kumar 62yr/Male	Edentulous ridge wrt 16,17,23,26 ,27,31 32,36,37,41 ,42,43,44 47	Reduced bone height wrt posterior mandibular arch.	<u>ANDREWS BRIDGE WITH PRECISION ATTACHMENT</u>  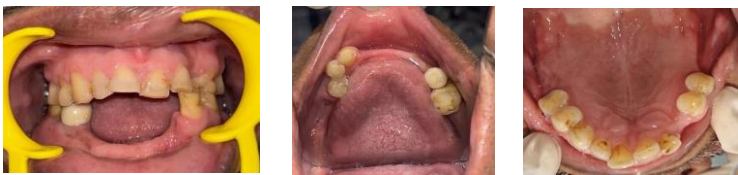 PRE – OP INTRAORAL  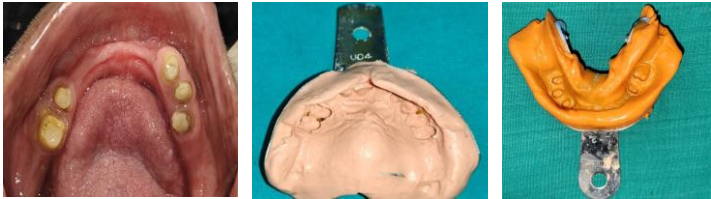 TREATMENT PROCEDURE  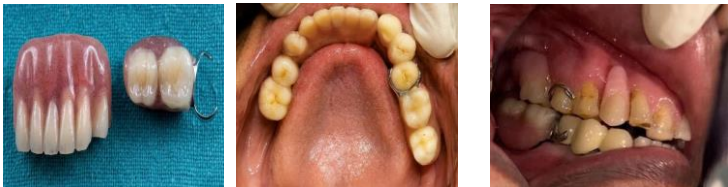 POST OP INTRAORAL
2.	34019	Tiya jaiswal 19yr/ Female	Partially edentulous wrt 21 Generalise d spacing in upper anteriors.		<u>DIGITAL SMILE DESIGN</u>  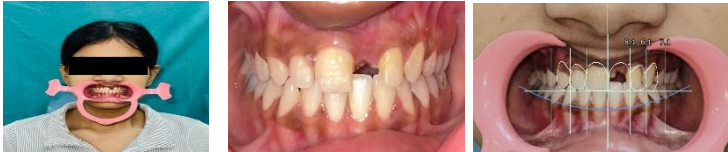 PRE – OP INTRAORAL  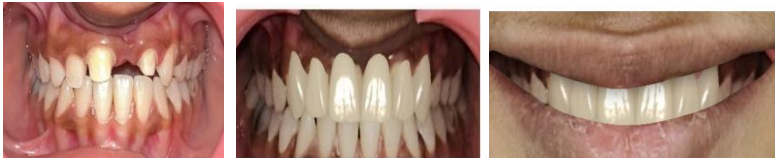 TREATMENT PROCEDURE  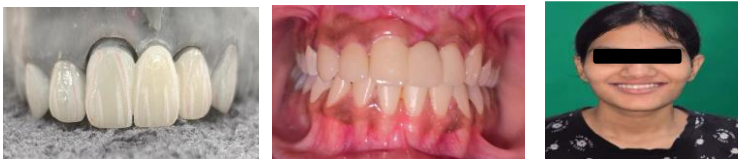 POST OP INTRAORAL

3.	86796	Meera devi 60yr/ Female	Complete edentulous w.r.t upper and lower arch with cleft palate and cleft lip.	<u>PALATAL OBTURATOR</u>  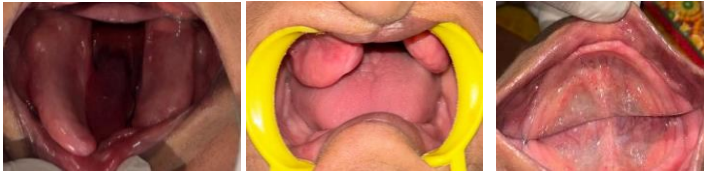 PRE – OP INTRAORAL  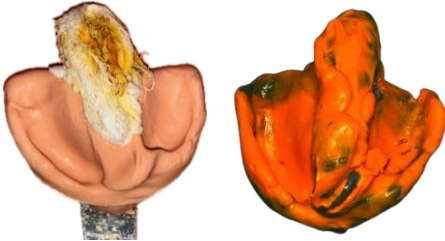 TREATMENT PROCEDURE  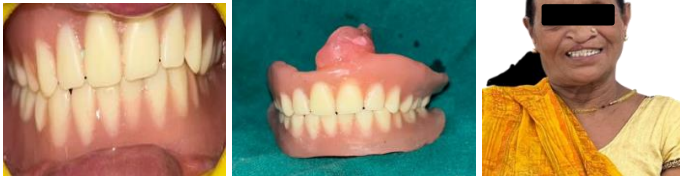 POST OP INTRAORAL & EXTRAORAL
----	-------	----------------------------	---	---